A Rare Presentation of Moyamoya Disease with Intraventricular Hemorrhage in an 8-Year-Old: A Case Report

Vivek Karn¹, Bibek Shrestha¹, Macchindra Lammichhane², Radha Chaudhary², Priyesh Shrestha², Pradeep Gupta², and Nabin Dhakal¹

January 27, 2025

Hosted file

 $\label{local_moyal_moyal_docx} Moya \ moya.docx \ available \ at \ https://authorea.com/users/875299/articles/1262288-a-rare-presentation-of-moyamoya-disease-with-intraventricular-hemorrhage-in-an-8-year-old-a-case-report$

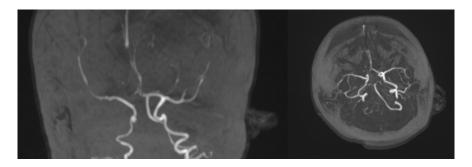

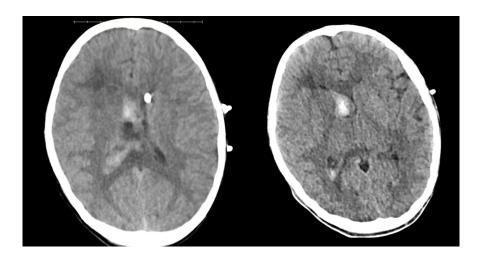

¹Tribhuvan University Institute of Medicine

²Tribhuvan University Teaching Hospital